

CEREBELLAR DEGENERATIONS CLINICAL NEUROBIOLOGY

atillaengin.com

CEREBELLAR DEGENERATIONS CLINICAL NEUROBIOLOGY





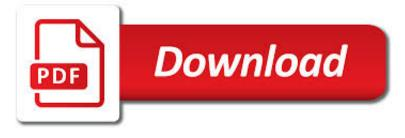

CEREBELLAR DEGENERATIONS CLINICAL NEUROBIOLOGY

atillaengin.com



CEREBELLAR DEGENERATIONS CLINICAL NEUROBIOLOGY

atillaengin.com

CEREBELLAR DEGENERATIONS CLINICAL NEUROBIOLOGY atillaengin.com



cerebellar degenerations clinical neurobiology pdf

The patient is a 28-year-old architect with a four-year history of progressive cerebellar degeneration. Abnormalities on examination were confined to the cerebellar system, including abnormal eye movements, dysarthria and loss of coordination of extremities and gait.

Dysmetria of thought: clinical consequences of cerebellar

Words - Ebook download as Text File (.txt), PDF File (.pdf) or read book online.